

## INTERNATIONAL AYURVEDIC MEDICAL JOURNAL





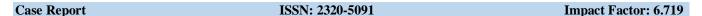

# ROLE OF VIRECHANA AND JALUKA-KARMA IN MANAGEMENT OF ECZEMA (VICHARCHIKA) – A CASE STUDY

Priyanka Uniyal<sup>1</sup>, Mayank Bhatkoti<sup>2</sup>

<sup>1</sup>Department of Panchakarma (PG Scholar), State Ayurvedic College Gurukul, Haridwar Gurukul Campus (U.A.U), Haridwar

<sup>2</sup>Department of Panchakarma (Associate Professor), State Ayurvedic college Gurukul, Haridwar Gurukul Campus (U.A.U), Haridwar

Corresponding Author: piyuuniyal3@gmail.com

https://doi.org/10.46607/iamj14p7042023

(Published Online: May 2023)

**Open Access** 

© International Ayurvedic Medical Journal, India 2023

Article Received: 01/04/2023 - Peer Reviewed: 15/04/2023 - Accepted for Publication: 30/04/2023.



## **ABSTRACT**

Introduction: An eczema is a common form of dermatitis that causes inflammation of the epidermal layer of skin. It results from various internal and external factors which are related to allergic conditions or hypersensitivity that causes inflammation. Eczema impairs the quality of life and has significant psychological and social distress. Managing eczema can help in improving a patient's quality of life. In Ayurveda, it is described by the term *Vicharchika* which is a *Rakta Pradoshaja Vikara* and is included under *Kshudra Kushta*. Material and method: In this study, a male patient of 20-year-old presented with complaints of a dry scaly lesion (approx. 5cm×3cm) with intense itching and burning sensation over the dorsum of the bilateral foot for 6 months. Diagnosis: This condition in Ayurveda was diagnosed as *Vicharchika*. Intervention: In this present study, an attempt is made to study the combined efficacy of *Virechana* and *Raktamokshan* in Eczema (*Vicharchika*). Outcome: The patient had significant relief in the symptoms of *Vicharchika*. There was a marked improvement in itching and dryness. Result and Conclusion: The result was assessed by improvement in the patient's symptoms before and after the treatment. *Virechana* and *Raktamokshan* are the best lines of treatment in the management of (*Kushta*) skin disorders.

Key words: Virechana, Kshudra Kushta, Vicharchika, Raktamokshan

## INTRODUCTION

Eczema, also known as atopic dermatitis, is the most common form of dermatitis. Genetic as well as environmental factors are thought to play a part in the pathogenesis. Eczema is commonly known as the "itch that rashes" due to dry skin that leads to a rash as a result of scratching or rubbing<sup>1</sup>. It is characterised by dry, scaly lesions, pruritus, and cracked skin sometimes leads to lichenification. This is a psychological challenge faced by the patient which affects his social life and makes him feel solitary. *Vicharchika* comes under *Kshudra Kushta*<sup>2</sup> have *Tridosha* involvement with the dominancy of *Kapha*.

#### CASE REPORT

A 20-year male patient presented with a dry scaly lesion (approx. 5cm×3cm) with intense itching over the dorsum of the bilateral foot for 6 months. Patients also complaint of a burning sensation over the area and disturbance in sleep due to intense itching. He took treatment from nearby hospitals but did not get any significant results. So, he came to Panchkarma O.P.D of UAU, Gurukul Campus for further treatment.

Name: Nirmal Kumar, Age: 20, Sex: M

OPD/IPD No.: 3091/21450 Address:

Khanna Nagar, Haridwar Religion: Hindu

Treatment History: The patient was taking anti-

fungal drugs.

**Personal History:** Appetite: Normal

Bowel: Constipation Sleep: Disturbed Urine: clear Addiction: Tea Diet: Vegetarian

Oedema/Clubbing/Icterus: Not present

**Physical examination**Body weight: 70kg

Height: 170cm

Blood Pressure: 110/70 mm Hg

Pulse rate: 78/min Respiration rate: 16/min Temperature: Afebrile Skin examination

No. Of leasion: 1 Area: localised Size: 5cm×3cm

Area of skin affected: B/L Dorsum of foot

Surface: dry Borders: irregular

Texture: rough Associated with itching and burning

Investigation

Routine haematology was within normal limits.

**Assessment Criteria** 

Subjective Parameters<sup>3</sup>: 1. *Kandu* (itching)

2. *Rukshta* (dryness)

3. Shyava Varna (skin discoloration)

Kandu(itching)	Grade	Rukshta(dryness)	Grade	Shyava Varna (skin discoloration)	Grade
No itching	0	No line on scratching by nail	0	Normal color	0
Mild/occasional	1	Faint line on scratching by nail	1	Near to normal color	1
Moderate/tolerable itching	2	Excessive dryness leading to itching	2	Reddish discoloration	2
Severe itching (disturb sleep)	3	Dryness leading to cracks and bleed	3	Deep black reddish discoloration	3

**Treatment:** The patient was administered classical *Virechana* and *Jaluka-Karma*. The procedure was administered to the patient.

## Deepan-Pachana for 3 days

- 1. Chitrakadi vati 2 TDS
- 2. Dhanyak Phanta 100 ml BD

## Snehpan for 5 days

Procedure	Days	Medicine	Dose	Date	Observation
	1		40ml	1/10/22	-
	2		80ml	2/10/22	-
	3	Panchtikta ghrita	120ml	3/10/22	
Snehpan	4		160ml	4/10/22	Snehdwesh
	5		180ml	5/10/22	Adhastad Snehdarshan

## Sarvang Abhyanga and Swedana

By *Tila Taila* for 30 minutes 3 consecutive days (6/10/22 to 8/10/22)

## Virechana Karma

S.No.	Procedure	Medicine	Vega	Date
1	Virechana	1) Trivritta Yavkutta 100gm		6/10/22
		2) Amaltas Phalmajja 30 gm		
		3) Kutki Powder 20 gm	17	
		4) Castor oil 150 ml		
		5) 2tab I <i>ccha Bedhi</i>		
2	Samsarjana Karma	Diet regimen: Rice gruel	-	6/10/22 to 10/10/22
	For 5 days			

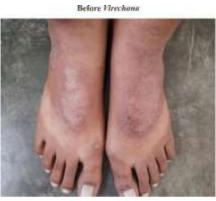

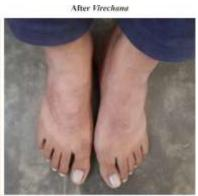

Jaluka-Karma: Jaluka-Karma was done after 7 days of Virechana Karma on 17/10/22.

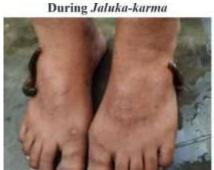

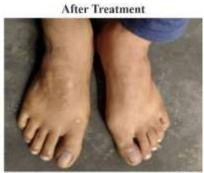

## Comparison of Symptoms before and after treatment

Symptoms	BT	AT
Kandu(itching)	3	0
Rukshta(dryness)	2	1
Shyaya Varna(skin discoloration)	3	1

## **DISCUSSION**

As per the present case study, it can be concluded that *Virechana* along with *Jaluka-Karma* is very effective in the management of *Vicharchika*. The patient was administered *Deepan-Pachan* to enhance digestive fire so it would be helpful in the proper digestion of *Sneha*. After that *Panchatikta Ghrita* was given to the patient in increasing doses to achieve *Samyak Snehan lakshan*. *Virechana Karma* was done by a decoction of *Trivritta Yavkuta*, *Amaltas*, *Kutki*, and castor oil. As *Vicharchika* is a type of *Kshudra Kushta* which is considered as *Rakta Pradoshaja Vikara* and there is vitiation of *Rakta* and *Pitta* which can be very well cured by the combined effect of *Virechana* and *Jaluka-Karma*.

## CONCLUSION

*Vicharchika* is a skin disorder that has a similar clinical presentation as eczema characterised by dry, scaly lesions, pruritus, and cracked skin sometimes

leads to lichenification. In the present case study combined effect of both *Virechana* and *Jaluka-Karma* has shown significant results. Dryness, itching, and discoloration were reduced and thickened, and scaly skin slowly become normal during the course of treatment.

#### REFERENCES

- 1. https://www.ncbi.nlm.nih.gov/books/NBK538209/
- Agnivesha. Charaka, Dridhabala, CharakaSamhita Part II, Chikitsasthana, Kushtha Chikitsa Adhyaya, 7/30. Reprint. Varanasi: Chaukhambha Bharati Academy; 2006. p. 253. Hindi commentary by Kashiram Shastri and Gorakhnath Chaturvedi.
- Abhijeet Bharamgonda. "A clinical study of management of Vicharchika (eczema) by Brihat Haridrakhanda and lepa of Arka Taila in children". 2009, dept of P.G studies in Kaumarbhritya S.D.M college of Ayurveda and hospital, Hassan -573201.

## Source of Support: Nil

**Conflict of Interest: None Declared** 

How to cite this URL:Priyanka Uniyal & Mayank Bhatkoti: Role of Virechana and Jaluka-Karma in management of Eczema (Vicharchika) – A case study. International Ayurvedic Medical Journal {online} 2023 {cited May 2023} Available from: